

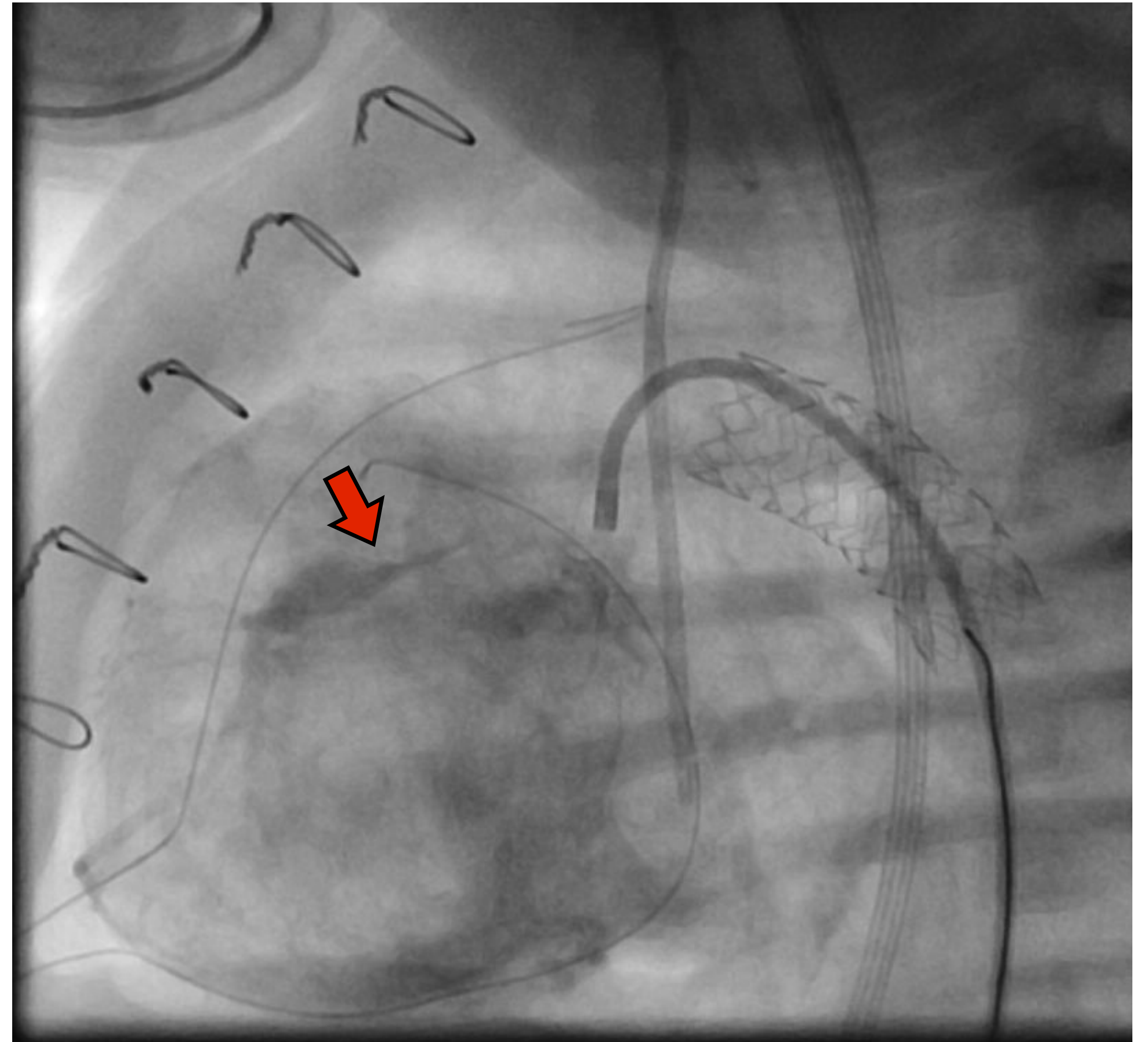
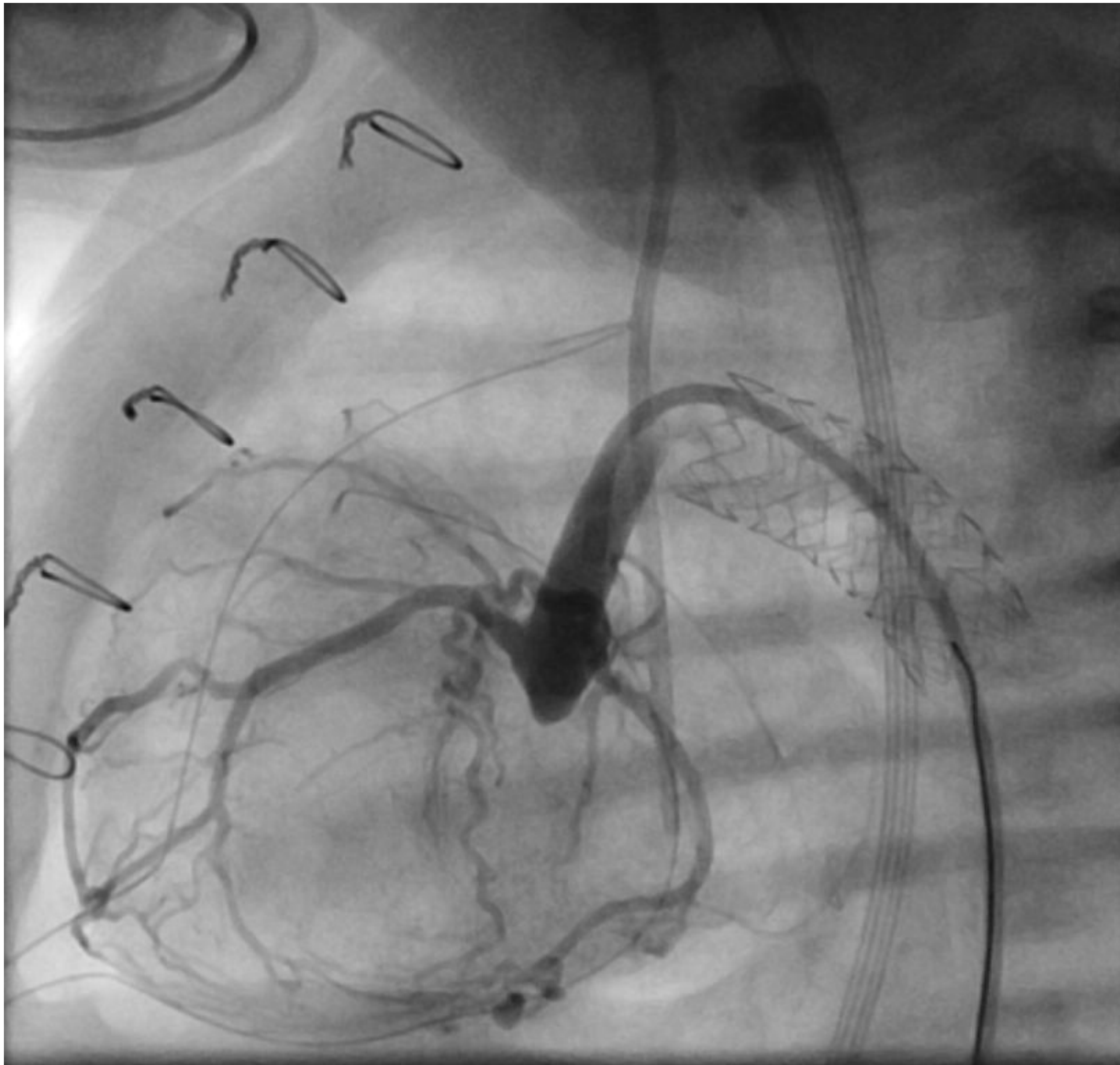


Figura 1. Imagens de estudo hemodinâmico de coronárias. Seta vermelha - estenose de óstio de seio coronário adicional.